



Good's syndrome with increasing $\gamma\delta$ T-lymphocyte subpopulation: A case report

Gudov sindrom praćen porastom podgrupe $\gamma\delta$ T-limfocita

Dragana Tadić*, Olivera Marković[†], Nada Kraguljac-Kurtović[‡], Olinka Drobnjak-Tomašek*

*Clinical Hospital Center "Bežanijska kosa" Belgrade, Serbia; [‡]Clinic of Hematology, Clinical Center of Serbia, Belgrade, Serbia; [†]Faculty of Medicine, University of Belgrade, Belgrade, Serbia

Abstract

Introduction. Good's syndrome is a rare cause of adult-onset immunodeficiency associated with thymoma. Good's syndrome should be considered in patients older than 40 years with the history of frequent infections. An abnormal immunoglobulin profile needs further investigation and flow cytometry which is crucial for establishing the diagnosis of Good's syndrome. **Case report.** We present a 56-year-old man with Good's syndrome diagnosed after a two-year history of recurrent infections. Examination of immune status of the patient showed decreased serum levels of all immunoglobulins. Flow cytometry of peripheral blood lymphocyte revealed markedly reduced peripheral B cells, CD4 T-cell lymphopenia, inverted CD4/CD8 T-cell-ratio 0.37 (CD4 – 20.82%, CD8 – 70.7%). Analysis of the subpopulations of T-lymphocytes showed relative increasing $\gamma\delta$ T cell receptor (TCR) T lymphocytes. Computed tomography scan of the chest showed a mediastinal mass compatible with thymoma of the diameter of 40 mm. After initiation of intravenous immunoglobulins the patient was in the good clinical condition and without bacterial complications. As the patient refused the operative treatment we continued to control the mediastinal tumor mass which did not increase during a 3-year follow-up. **Conclusion.** The presented patient had a typical immunological finding for Good's syndrome, but also the increase in $\gamma\delta$ TCR T-lymphocyte subpopulation for which it is difficult to determine whether this is pathogenetic or secondary reactive event.

Key words: acquired immunodeficiency syndrome; thymoma; comorbidity; adult; diagnosis, differential; flow cytometry.

Apstrakt

Uvod. Gudov sindrom je redak oblik imunodeficijencije kod odraslih udružene sa timomom. Na Gudov sindrom treba misliti kod bolesnika starijih od 40 godina sa istorijom čestih infekcija. Sniženje koncentracije imunoglobulina u serumu zahteva dalje ispitivanje uključujući protočnu citometriju koja je od ključnog značaja za postavljanje dijagnoze Gudovog sindroma. **Prikaz bolesnika.** Prikazali smo bolesnika, starog 56 godina, kod koga je postavljena dijagnoza Gudovog sindroma posle dvogodišnjeg perioda ponavljanih infekcija. Imajući u vidu snižen nivo svih imunoglobulina u serumu urađena je protočna citometrija limfocita periferne krvi. Ovom metodom utvrđeno je potpuno odsustvo B-ćelija, CD4 limfopenija, inverzan odnos CD4/CD8 T-ćelija – 0,37 (CD4 – 20,82%, CD8 – 70,7%). Analiza subpopulacija T-limfocita pokazala je relativno povećanje $\gamma\delta$ T ćelijski receptor (TCR) T limfocita. Kompjuterizovana tomografija (KT) grudnog koša viđena je medijastinalna tumorska masa koja odgovara timomu prečnika 40 mm. Posle započinjanja lečenja mesečnom primenom intravenskih imunoglobulina došlo je do značajnog sniženja infektivnih komplikacija. S obzirom na to da je bolesnik odbio operativno lečenje nastavljeno je KT praćenje medijastinalne tumorske mase koja se nije povećala tokom 3-godišnjeg perioda. **Zaključak.** Kod prikazanog bolesnika protočnom citometrijom utvrđen je nalaz tipičan za Gudov sindrom, ali je registrovano i povećanje subpopulacije $\gamma\delta$ TCR T limfocita za koje nije jasno da li je patogenetski ili reaktivni događaj.

Ključne reči: imunitet, sindromi stečenog nedostatka; timom; komorbiditet; odrasle osobe; dijagnoza, diferencijalna; citometrija, protočna.

Introduction

Good's syndrome (GS) is a rare cause of combined B- and T-cell immunodeficiency in adults associated with thymoma¹. It was first described in 1954 by Good², who reported hypogammaglobulinemia in an adult patient with thymoma. It is a rare type of adult-onset immunodeficiency characterized by hypogammaglobulinemia, lower number or absence of peripheral blood B-cells, and variably, defects in cell-mediated immunity³. The patients with Good's syndrome have a bone marrow defects impairing B-cell maturation and deficiencies in other cell lineages¹. It was often considered as a subset of common variable immunodeficiency (CVID) with thymoma, whereas nowadays this disorder is classified as a distinct entity by the International Union of Immunological Societies Expert Committee for Primary Immunodeficiency⁴.

unds showed normal breathing, with inspirium basal crackles in both sides, and there was no hepatosplenomegaly or lymphadenopathy. A complete blood count revealed leukocytosis ($11 \times 10^9/L$) with neutrophilia in differential, normal erythrocyte and platelet counts. The patient's blood chemistry showed elevation of acute phase reactants of inflammation [sedimentation of erythrocytes (SE) 56/h, C-reactive protein (CRP) 44 mg/L, fibrinogen 5.4g/L]. Serum levels of all immunoglobulins were decreased (Table 1). Examination of bone marrow aspirate specimen revealed mild hypercellularity without pathological finding. Immunoserological analyses of rheumatic factor, antinuclear antibodies, anion gap metabolic acidosis (AGMA), and cryoglobulins were negative. Antibodies to human immunodeficiency virus were negative. Proteinuria was 0.4 g/24 h. Serum and urine immunofixation did not demonstrate any monoclonal component. Tumor markers

Table 1

Parameters	Results I May 2009	Results II Feb 2014	Referent ranges
IgA (g/L)	< 0.01	< 0.1	0.7–4.0
IgM (g/L)	< 0.0117	< 0.01	0.4–2.3
IgG (g/L)	3.53	4.2	7.0–16
B-Ly (%)	0	0	3–13
T-Ly (%)	79	89	65–84
T-Ly (cell/ μ l)	1,042	1602	1,084–2,822
CD4 ⁺ T-Ly (%)	21	20	32–57
CD4 ⁺ T-Ly (cell/ μ l)	275	360	703–1,588
CD8 ⁺ T-Ly (%)	56%	43	16–38
CD8 ⁺ T-Ly (cell/ μ l)	738	744	259–1,150
CD4 ⁺ /CD8 ⁺ index	0.37	0.47	1.07–2.77
$\alpha\beta$ T-Ly (% of T-Ly)	86%	70	87–94
$\gamma\delta$ T-Ly (% of T-Ly)	11%	30	2–6
NK cells (CD3 ⁻ CD16 ⁺ CD56 ⁺)	21%	21	8–32
NK cells (CD3 ⁻ CD16 ⁺ CD56 ⁺)/ μ L	271	378	208–1,097

Ig – immunoglobulin; Ly – lymphocytes; NK cells – natural killer cells.

We presented the patient with typical immunological findings for Good's syndrome (hypogammaglobulinemia, few or absent B-cells, CD4⁺ T-cell lymphopenia and abnormal CD4⁺/CD8⁺ T-cell ratio), associated with increasing of $\gamma\delta$ T-lymphocyte subpopulation.

Case report

A 56-year-old patient, was hospitalized for the first time in our department in April 2010. His main symptoms were prolonged cough with scanty yellowish sputum during two weeks, diarrhea, with occasionally mucous stools and weight loss. His condition started 2 years before when he had repeated outpatient visits and hospital admissions either from diarrhea or respiratory tract infections (frequent episodes of sinusitis and pneumococcal pneumonia three times). Two months before admission sinus surgery had been done because of frequent sinusitis.

The patient had never smoked, nor consumed alcohol, and his family history was noncontributory.

Physical examination on admission to our hospital revealed a fever of 38.2°C and moist skin. Auscultation of lung so-

carcinoembryonic antigen (CEA), alpha fetoprotein (AFP), cancer antigen 19-9 (CA 19-9), and prostate specific antigen (PSA), were in referent ranges. Cutaneous test of cell mediated immunity purified protein derivative (PPD3) showed anergy. Culture of throat and nose yielded *Streptococcus pneumoniae*. Culture of sputum showed the presence of *Candida albicans*. The analysis of specimen smear for acid-fast bacilli was negative. Otorhinolaryngological finding showed chronic rhinosinusitis and recurrent endonasal polypus. Radiography of frontal and maxillar paranasal caves showed signs of chronic inflammation. The posteroanterior chest radiography showed reticulonodular changes in the lower parts both pulmonary fields. Computed tomography (CT) scan of the chest, showed a mediastinal mass compatible with thymoma of the diameter of 40 mm, bronchiectasies, and reticulonodular changes in the lower parts both pulmonary fields, that correspond to fibrosis (Figure 1). Abdominal ultrasound, gastroscopy and colonoscopic examination disclosed the normal findings. Flow cytometric immunophenotyping of peripheral blood lymphocytes revealed undetectable levels of peripheral B-cells, CD4⁺ T-cell lymphopenia, as well as inverted CD4⁺/CD8⁺ T-cell ratio

(Table 1). Analysis of T-lymphocytes regarding the type of T-cell receptor (TCR) expression, showed relative increasing of $\gamma\delta$ T-lymphocyte subpopulation (11% of T-cells).



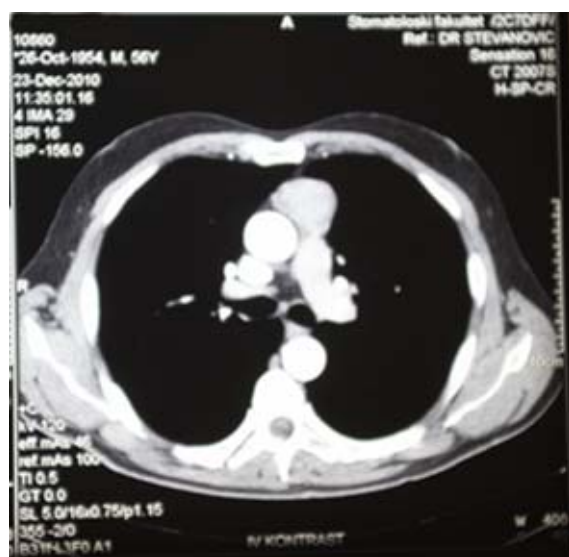

Fig. 1 – Computed tomography (CT) of the chest showing mediastinal mass compatible with thymoma (diameter of 40 mm).

Bearing in mind the above findings, diagnosis of Good's syndrome was established. Thus, the patient was treated with intravenous polyclonal immunoglobulins in the four-week intervals. After initiation of intravenous immunoglobulins, the patient was in good clinical condition and without bacterial complications, but with recurrent episode of herpes zoster infection. We considered to do thymectomy, however the patient refused surgical intervention. The mediastinal tumor mass was regularly monitored by CT scan and did not increase during a 4-year follow-up. Control flow cytometric immunophenotyping of peripheral blood, after a 5-year follow-up, confirmed the persistence of absolute B-cell lymphopenia, CD4⁺ T-cell lymphopenia (360 cells/ μ L), as well as inverted CD4/CD8 T-cell ratio (0.47). Moreover, a relative increase of $\gamma\delta$ T-lymphocyte subpopulation was detected (30% of T-cells).

Discussion

Good's syndrome, defined as thymoma associated with immunodeficiency, is a rare cause of combined B- and T-cell immunodeficiency in adults, represented with a similar frequency in male and female patients¹. It can occur in children, although this is extremely rare⁵. Its exact prevalence is unknown but it only represents 1% to 2% of patients, which are treated by intravenous immunoglobulin (IVIG) therapy for a primary deficiency of immunoglobulins¹. Patients with Good's syndrome usually present in the 4th or 5th decade of life. According to the literature data, the mean age of initial symptoms was 56 years (range, 29–75)^{3,6}. Similarly, in the presented patient the diagnosis of Good's syndrome was established when he was 56 after a 2-year history of recurrent infections.

The pathogenesis of Good's syndrome is unknown, but there are two hypotheses⁷. *In vitro* studies showed defects in B-cell precursor growth and differentiation and T-lymphocyte pro-

liferation as well as interleukin-2 production⁸. It has been demonstrated that T-lymphocytes from patients with thymomas can inhibit immunoglobulin production in healthy controls¹. Loss of B-cell function is probably due to autoimmune destruction by T-cells or autoantibodies^{1,9}. It is supported by the frequent association of Good's syndrome and various autoimmune diseases⁹. They include pure red cell aplasia, myasthenia gravis, oral lichen planus, aplastic anemia, macrocytic anemia, leucopenia, thrombocytopenia, monoclonal gammopathy and autoimmune hemolytic anemia⁹.

The principal immunological findings in Good's syndrome are hypogammaglobulinemia, few or absent peripheral blood B-cells, an abnormal CD4⁺/CD8⁺ T-cell ratio, CD4⁺ T-cell lymphopenia, and impaired T-cell mitogenic responses¹. Almost all patients have reduced serum IgG, IgA and IgM. Flow cytometric immunophenotyping of peripheral blood lymphocytes of our patient showed all of changes consistent with Good's syndrome. Besides, relative increasing of $\gamma\delta$ T-lymphocyte subpopulation was noticed, which was persistent finding after a 5-year follow-up. Lymphocyte bearing the $\gamma\delta$ TCR comprise a small proportion (5%) of the total peripheral blood lymphocytes¹⁰. An increased proportion of circulating $\gamma\delta$ T-cells has been found in infections, T-cell leukemia as well as in patients with some primary immunodeficiencies, such as CVID, Wiskott-Aldrich syndrome, ataxia teleangiectasia, with or without infections at the time of evaluation^{11,12}. It is not known whether increasing of $\gamma\delta$ T-lymphocytes is a primary event involved in the pathogenesis of the disease or a reactive event emerged as the consequence of the disease or chronic antigenic stimulation induced by bacterial or viral antigens. It has been hypothesized that $\gamma\delta$ T-lymphocytosis may arise from dysregulation of $\gamma\delta$ TCR gene expression in association with defects in $\alpha\beta$ TCR gene expression¹². It was supported by the finding of markedly reduced CD4⁺/CD8⁺ T-cell index as observed in the presented patient.

The initial clinical presentation is either a mass-lesion thymoma or a recurrent infection^{13–15}. Thymoma occurs in 10% of patients with adult-onset hypogammaglobulinemia, whereas 6–11% of thymoma patients have hypogammaglobulinemia¹. Thymoma associated with infections appear almost simultaneously in 38% cases, in other cases diagnosis thymoma preceded the diagnosis of hypogammaglobulinemia (42%), infection, or diarrhea. In 20% of cases, thymoma is diagnosed 3 months to 15 years after other clinical manifestations^{8,9}. In the presented patient thymoma and hypogammaglobulinemia were diagnosed simultaneously, but after a 2-year period of frequent infection.

The main clinical characteristics of Good's syndrome are increased susceptibility to bacterial infections, opportunistic viral and fungal infections^{1,13,14,16,17}. Most patients experienced recurrent sinopulmonary infections secondary to encapsulated organisms (*Haemophilus influenzae*, *Streptococcus pneumoniae*), skin infections, bacterial diarrhea (*Giardia lamblia*, *Salmonella spp*, *Campylobacter jejuni*) and urinary tract infections. The most common virus infection is caused by cytomegalovirus. Infections caused by herpes simplex virus, human herpes virus type 8 and varicella-zoster virus are also frequent. Although systemic fungal infections are not characteristic for Good's syndrome, mucocutaneous candidiasis occur

in 24% of cases³. The presented patient had a typical history of recurrent sinopulmonary and skin infection and diarrhea that was the reason for immunological examination.

The prognosis of Good's syndrome is worse than X-linked agammaglobulinemia (XLA) and CVID and mortality of approximately 45% has been reported in a systematic review of 152 patients with this syndrome⁹. Thymoma itself is not believed to contribute towards excess mortality in this condition¹. The predominant causes of death are infections associated with immunodeficiency⁹.

Treatment of antibody deficiency in GS requires supplementary intravenous immunoglobulin replacement to maintain adequate levels of immunoglobulin. Their use improves infection control, reduce hospitalization and decrease the use of antibiotics⁹. The treatment of thymoma is surgical removal or debulking of the tumor and the most important indicator of a long-term prognosis is completeness of tumor resection¹⁵. Thymectomy has a favorable effect on associated conditions like myasthenia gravis and pure red cell aplasia. On the contrary, GS associated with thymoma in general is not resolved by surgical treatment of thymoma^{18,19}. In some cases, it was observed that it might worsen the hypogammaglobulinemia¹⁹. Hypogammaglobulinemia and clinical manifestations can last for years after thymectomy^{18,19-21}. It was suggested that the hypogammaglobulinemia is not directly caused by thymoma than by an autoimmune or other immunoregulatory processes⁸. Taking this into consideration, the question arises whether we

should do thymectomy in patients with GS and benign lesions which does not increase during follow-up. As the presented patient refused surgical treatment, we do not know what would be the effect of thymectomy on the course of the disease in him. The presented patient had a significant reduction of bacterial infections after regular immunoglobulin replacement. On the other side, he still had recurrent herpes zoster as a sign of persistently decreased cellular immunity.

Conclusion

Good's syndrome is extremely rare. The presented patient is first described patient with Good's syndrome in our country. Good's syndrome should be considered in all patients older than 40 years with frequent respiratory and gastrointestinal infections. An abnormal immunoglobulin profile needs flow cytometric analysis which is the gold standard for determination of immunological defects. Increased awareness about the clinical and immunological profile of this syndrome may increase its early recognition and prevent mortality. Further studies are needed to elucidate the pathogenesis and significance of $\gamma\delta$ T-lymphocyte subpopulation in this clinical entity.

Conflict of interests

The authors declare that they have no conflict of interests.

REFERENCES

1. Kelleher P, Mishra S.A. What is Good's syndrome? Immunological abnormalities in patients with thymoma. *J Clin Pathol* 2003; 56(1): 12–6.
2. Good R.A. Agammaglobulinemia: a provocative experiment of nature. *Bull University Minn Hosp Minn Med Fdn* 1954; 26: 1–19.
3. Tarr PE, Sneller MC, Mechanic LJ, Economides A, Eger CM, Strober W, et al. Infections in patients with immunodeficiency with thymoma (Good syndrome). Report of 5 cases and review of the literature. *Medicine* 2001; 80(2): 123–33.
4. Al-Herzi W, Bousfiha A, Casanova JL, Chapel H, Conley ME, Cunningham-Rundles C, et al. Primary immunodeficiency diseases: an update on the classification from the international union of immunological societies expert committee for primary immunodeficiency. *Front Immunol* 2014; 5: 162.
5. Watts RG, Kelly DR. Fatal varicella infection in a child associated with thymoma and immunodeficiency (Good's syndrome). *Med Pediatr Oncol* 1990; 18(3): 246–51.
6. Blore J, Haeney MR. Primary antibody deficiency and diagnostic delay. *Br Med J* 1989; 298(6672): 516–7.
7. Oritani K, Medina KL, Tomiyama Y, Ishikawa J, Okajima Y, Ogawa M, et al. Limitin: An interferon-like cytokine that preferentially influences B-lymphocyte precursors. *Nat Med* 2000; 6(6): 659–66.
8. Raschal S, Siegel J, Huml J, Richmond G. Hypogammaglobulinemia and anemia 18 years after thymoma resection. *J Allergy Clin Immunol* 1997; 100(6): 846–8.
9. Kelesidis T, Yang O. Good's syndrome remains a mystery after 55 years: A systematic review of the scientific evidence. *Clin Immunol* 2010; 135(3): 347–63.
10. Haas W, Pereira P, Tonegawa S. Gamma/delta cells. *Annu Rev Immunol* 1993; 11: 637–85.
11. Leiva LE, Junprasert J, Hollenbaugh D, Sorensen U. Central Nervous System Toxoplasmosis with an Increased proportion of Circulating $\gamma\delta$ T cells in patient with Hyper-IgM Syndrome. *J Clin Immunol* 1998; 18(4): 283–90.
12. Katial RK, Lieberman MM, Muehlbauer SL, Lust JA, Hamilos DL. Gamma/delta T lymphocytosis associated with common variable immunodeficiency. *J Clin Immunol* 1997; 17(1): 34–42.
13. Lee SH, Lee SM, Yang SC, Yoo CG, Kim YW, Shim YS, et al. A case of granulomatous lung disease in a patient with Good's syndrome. *Korean J Intern Med* 2008; 23(4): 219–22.
14. Ide S, Koga T, Rikimaru T, Katsuki Y, Oizumi K. Good's syndrome presenting with Cytomegalovirus pneumonia. *Intern Med* 2000; 39(12): 1094–6.
15. Jian L, Bin D, Haiyun W. Fatal pneumocystis pneumonia with good syndrome and pure red cell aplasia. *Clinical Infectious Diseases* 2004; 39(11): 1740–1.
16. Raschou-Jensen K, Katzenstein TL, Marquart H, Ryder L, Daugaard G. Diagnostic Dilemma: Lymphocytopenia in a Patient with Thymoma - Side Effect due to Irradiation Treatment or Development of Good's Syndrome. *Case Rep Oncol* 2010; 3(2): 240–4.
17. Johnson SB, Eng TY, Giaccone G, Thomas CR. Thymoma: update for the new millennium. *Oncologist* 2001; 6(3): 239–46.
18. Kitamura A, Takiguchi Y, Tochigi N, Watanabe S, Sakao S, Kurosaki K, et al. Durable Hypogammaglobulinemia Associated with

- Thymoma (Good Syndrome). Intern Med 2009; 48(19): 1749–52.
19. *Agarwal S, Cunningham-Rundles C.* Thymoma and immunodeficiency (Good syndrome): a report of 2 unusual cases and review of the literature. Ann Allergy Asthma Immunol 2007; 98(2): 185–90.
20. *Ohuchi M, Inoue S, Hanaoka J, Igarashi T, Tezuka N, Ozaki Y, et al.* Good syndrome coexisting with leukopenia. Ann Thorac Surg 2007; 84(6): 2095–7.
21. *Oshikiri T, Morikawa T, Sugiura H, Katoh H.* Thymoma associated with hypogammaglobulinemia (Good's syndrome): report of a case. Surg Today 2002; 32(3): 264–6.

Received on June 9, 2014.
Accepted on November 7, 2014.
Online First September, 2015.